

CHEMOSIS: HOW TO SCORE

Method: examine on slit-lamp

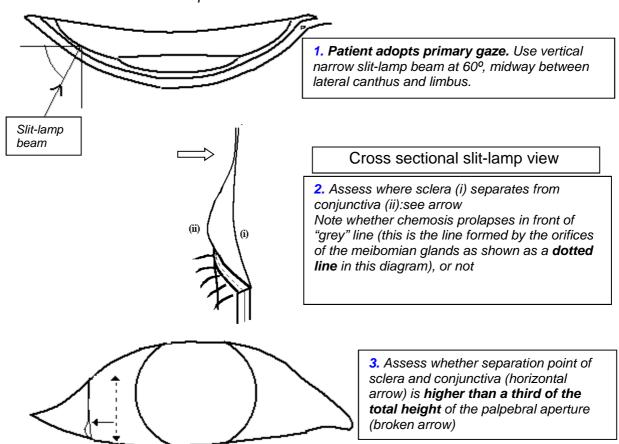

Mild chemosis (<1/3 total palpebral aperture height) is hard to distinguish from conjunctival folds common in elderly patients and known as conjunctivochalasis.

SCORING (slit lamp view)

NO chemosis

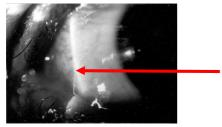

- Conjunctiva and sclera separate ≤1/3 of total height of palpebral aperture (arrow)
- Chemosis does not prolapse in front of grey line: Score is "no"
 CAS negative

DEFINITE chemosis

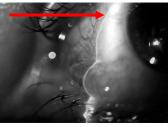

- Conjunctiva and sclera separate >1/3
 of total height of palpebral aperture
 (arrow) OR
- 2. Conjunctiva prolapses in front of greyline: Score is "yes"CAS positive